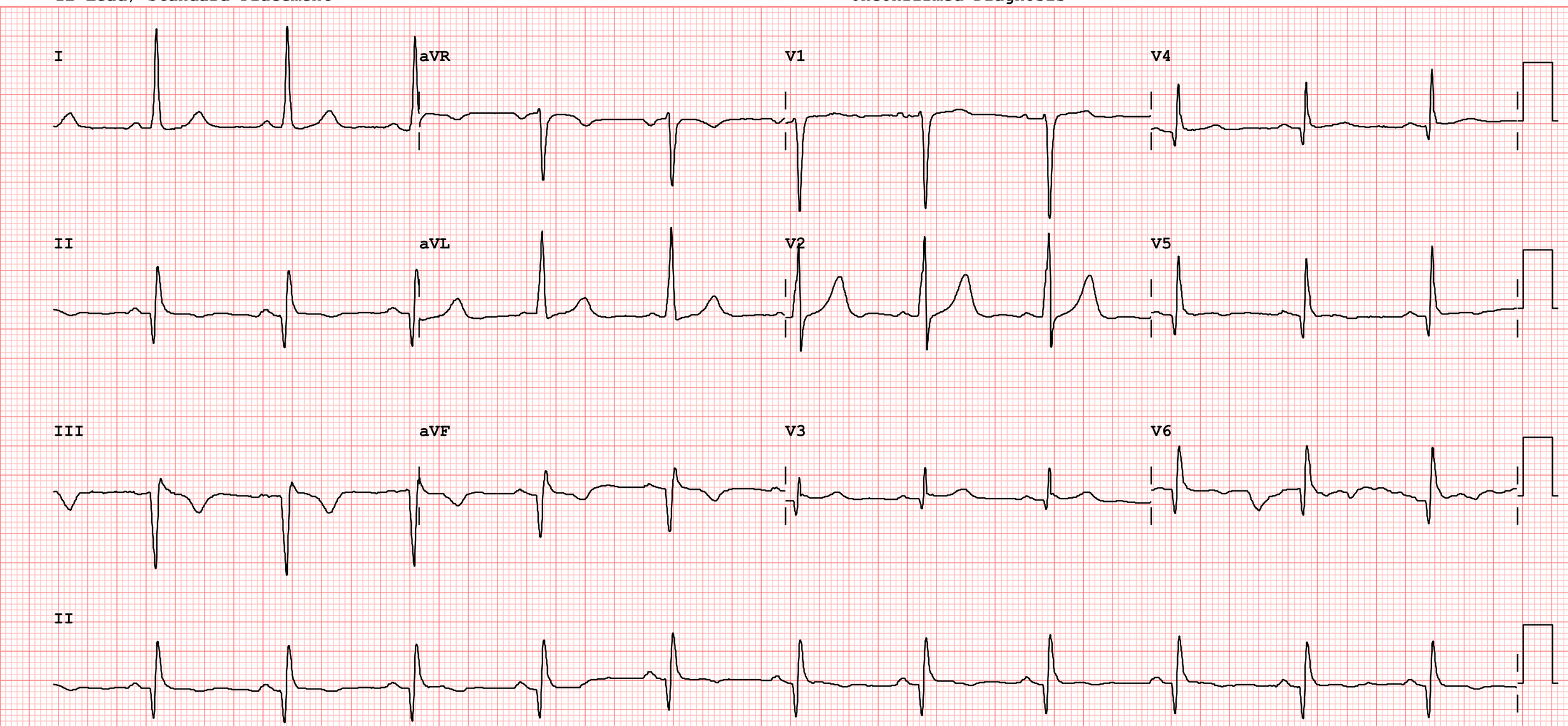
NIMMALA SHANKARRAJU 15/11/2022 09:54:32

62 Years Male SRINIVASA HEART CENTRE,HNK,WGL.

Rate	69	. SINUS RHYTHM.....normal P axis, V-rate 50- 99
RR	870	. LEFT VENTRICULAR HYPERTROPHY.....multiple voltage criteria
PR	152	. INFERIOR INFARCT, AGE INDETERMINATE.....Q>35mS, T neg, II III aVF
QRSD	118	. ANTEROLATERAL Q WAVES, PROBABLY DUE TO LVH.....Q >35mS in V4-V6,I,aVL & LVH
QT	443	
QTcB	475	
QTcF	464	
--AXIS--		
P	36	
QRS	-15	
T	-30	

- ABNORMAL ECG -

12 Lead; Standard Placement Unconfirmed Diagnosis



Device: Speed: 25 mm/sec Limb: 10 mm/mV Chest: 10.0 mm/mV F 60~ 0.15-150 Hz 100B CL P?